



Segmentation of breast MR images using a generalised 2D mathematical model with inflation and deflation forces of active contours

Rampun, A., Scotney, B., Morrow, P.J., Wang, H., & Winder, J. (2019). Segmentation of breast MR images using a generalised 2D mathematical model with inflation and deflation forces of active contours. *Artificial Intelligence in Medicine*, 97(n/a), 44-60. <https://doi.org/10.1016/j.artmed.2018.10.007>

[Link to publication record in Ulster University Research Portal](#)

Published in:
Artificial Intelligence in Medicine

Publication Status:
Published (in print/issue): 30/06/2019

DOI:
[10.1016/j.artmed.2018.10.007](https://doi.org/10.1016/j.artmed.2018.10.007)

Document Version
Author Accepted version

General rights
Copyright for the publications made accessible via Ulster University's Research Portal is retained by the author(s) and / or other copyright owners and it is a condition of accessing these publications that users recognise and abide by the legal requirements associated with these rights.

Take down policy
The Research Portal is Ulster University's institutional repository that provides access to Ulster's research outputs. Every effort has been made to ensure that content in the Research Portal does not infringe any person's rights, or applicable UK laws. If you discover content in the Research Portal that you believe breaches copyright or violates any law, please contact pure-support@ulster.ac.uk.

Segmentation of Breast MR Images using a Generalised 2D Mathematical Model with Inflation and Deflation Forces of Active Contours

Andrik Rampun, Bryan W. Scotney, Philip J. Morrow

*School of Computing and Information Engineering, Ulster University, Coleraine,
Northern Ireland, BT52 1SA*

Hui Wang

*School of Computing and Mathematics, Ulster University, Jordanstown, Newtownabbey,
Northern Ireland, BT37 0QB*

John Winder

School of Health Sciences, Ulster University, Newtownabbey, Northern Ireland, BT37 0QB

Abstract

In medical computer aided diagnosis systems, image segmentation is one of the major pre-processing steps used to ensure only the region of interest, such as the breast region, will be processed in subsequent steps. Nevertheless, breast segmentation is a difficult task due to low contrast and inhomogeneity, especially when estimating the chest wall in magnetic resonance (MR) images. In fact, the chest wall ~~is~~ comprises of fat, skin, muscles, and the thoracic skeleton, which can misguide automatic methods when attempting to estimate its location. The objective of the study is to develop a fully automated method for breast and pectoral muscle boundary estimation in MR images. Firstly, we develop a 2D breast mathematical model based on 30 MRI slices (from a patient) and identify important landmarks to obtain a model for the general shape of the breast in an axial plane. Subsequently, we use Otsu's thresholding approach and Canny

[☆]Fully documented templates are available in the elsarticle package on CTAN.

^{*}Corresponding authors: A. Rampun, P. J. Morrow and B. W. Scotney

Email address: y.rampun, pj.morrow, bw.scotney@ulster.ac.uk (Andrik Rampun, Bryan W. Scotney, Philip J. Morrow)

edge detection to estimate the breast boundary. The active contour method is then employed using both inflation and deflation forces to estimate the pectoral muscle boundary by taking account of information obtained from the proposed 2D model. Finally, the estimated boundary is smoothed using a median filter to remove outliers. Our two datasets contain 60 patients in total and the proposed method is evaluated based on 59 patients (one patient is used to develop the 2D breast model). On the first dataset the proposed method achieved Jaccard= $81.1\% \pm 6.1\%$ and dice coefficient= $89.4\% \pm 4.1\%$ and on the second dataset Jaccard= $84.9\% \pm 5.8\%$ and dice coefficient= $92.3\% \pm 3.6\%$. These results are qualitatively comparable with the existing methods in the literature.

Keywords: Breast MRI, Breast Segmentation, Pectoral Segmentation, Computer Aided Diagnosis, Active Contours

1. Introduction

In 2014 there were 55,200 new cases of breast cancer diagnosed in the United Kingdom (UK). This approximates to 150 cases diagnosed every day on average, making breast cancer the most common cancer in the UK [1]. Similarly, in Europe, this disease is also the most common cancer overall, with more than 460,000 new cases diagnosed in 2012; the highest and lowest incidence rates are in Belgium and Bosnia Herzegovina, respectively; and the UK breast cancer incidence rates are the 6th highest in Europe [2]. Although the survival rates in most developed countries have been increasing in the last decade due to improved screening methods, much effort still needs to be invested in fighting this disease.

The use of computer-aided diagnosis (CAD) systems in medical applications as a ‘second reader opinion’ is becoming popular due to its consistency, reliability, and speed. However, before further analysis can be done, it is crucial for the computer algorithm itself to capture regions of interest accurately. In breast CAD, breast segmentation is an important first pre-processing step to speed up the subsequent processes without losing any important anatomical information

[3, 4, 5, 6, 7, 8, 9, 10, 11]. For example, breast segmentation (estimating the breast boundary and chest wall boundaries) removes unnecessary regions such as the heart, lung and liver. This will narrow down the area to be analysed by the computer algorithm, hence speeding up the analysis process. On the other hand, in magnetic resonance imaging (MRI) volume assessment breast segmentation alone is important as an alternative measurement of breast density[5, 12, 13] and 3D breast reconstruction [14]. For example, dense breasts tend to have higher volume/weight, and this is important information for the surgeon during the breast reconstruction. However, a fully automated method to estimate the breast and chest wall boundaries is a challenging task due to large variations in breast size and shape, intensity inhomogeneity, image artifacts and other noise errors [7].

The existing studies in the literature can be divided into three categories which are anatomical model-based, classifier-based, clustering-based and a hybrid method which is a combination of any of them. Each category has its own strength and weaknesses. For example a model-based method is efficient but relying heavily on the model which can produce extremely poor results in cases where anatomical landmarks are invisible in the image. On the other hand, a classifier-based method can produce good results but there are many hyper-parameters need to be tuned and can be time consuming due to the training process. A clustering-based method is another alternative that can produce fast results but it is very sensitive to intensity inhomogeneity resulting to over-segmentation or under-segmentation. A hybrid method can provide better results as it combines different advantages of each category such as efficient, less sensitive with noise and less dependent with anatomical landmarks. However it is often deemed to be semi-automatic (e.g., requires user initialisation or *prior* knowledge from the user) and requires more complex pre-processing (e.g., image registration) and post-processing (e.g., curve smoothing).

To encounter some of the deficiencies in the existing studies, we present a fully automatic method for estimating the breast and pectoral muscle boundaries in MR images. The proposed method consists of the following phases: (a)

pre-processing, (b) the development of a mathematical 2D breast model which
 50 covers landmark identification, (c) breast boundary estimation, (d) pectoral
 muscle boundary estimation and (e) post-processing. The novel contribution of
 our study is that we develop a simple mathematical 2D breast model and show
 how it can be used for breast segmentation in MR images in conjunction with
 active contour models (ACM). Furthermore, we studied how the inflation and
 55 deflation forces in active contour models can be used simultaneously to estimate
 the chest wall (pectoral muscle) boundary. To the best of our knowledge, this
 is the first time the Geodesic ACM model has been used in exploiting deflation
 and inflation forces applied to the breast segmentation problem. In comparison
 to the existing methods in the literature, our method is different in terms of:

- 60 1. Lower dependency on anatomical knowledge. Our method depends only
 on anatomical knowledge during the process of constructing the 2D breast
 model.
2. No *prior* knowledge is required during the segmentation phase.
3. No image registration step is required.
- 65 4. No clustering is needed. Our proposed method employs an ACM which
 evolves based on the appearance of gradient information close to the initial
 contour.

The paper is organised as follows: In Section 2 we review some of the exist-
 ing methods in the literature followed by some variations of ACMs; Section 3
 70 presents the technical aspects of the proposed method, covering the construction
 of the 2D breast model and the estimation of the breast and pectoral muscle
 boundaries. We present experimental results and **discuss the effects of various
 parameter values on performance in Section 4. We discuss some of the limita-
 tions of the study, future directions, qualitative comparison with the existing
 75 methods in the literature and explanations about the weaknesses of the proposed
 method in Section 5.** Finally, Section 6 summarises the work and presents some
 conclusions.

2. Literature Review

This section will briefly describe some of the current studies in chest wall
80 segmentation and various active contour models.

2.1. Related Work

In comparison to breast segmentation in mammograms, the number of studies that have been undertaken to estimate both breast and pectoral muscle boundaries in MR images is relatively small. This is probably due to the lack of
85 publicly available data and lack of ground truth available from expert radiologists. In contrast, breast mammogram databases such as Mammographic Image Analysis Society (MIAS) [15], INBreast [16], Breast Cancer Digital Repository (BCDR) [17] and Digital Database for Screening Mammography (DDSM) [18] are publicly available with ground truth, making the development of breast seg-
90 mentation in mammograms more popular. Our study is closely related to the studies previously conducted by Giannini *et al.* [4], Wang *et al.* [3], Gubern-Mérida [5], Rosado-Toro *et al.* [6], Thakran *et al.* [7], Milenković *et al.* [8], Fooladivanda *et al.* [9], Wu *et al.* [10] and Jiang *et al.* [11].

Early studies [19, 20] have attempted to segment the breast region using
95 a thresholding-based method followed by morphological operations which are efficient and could produce good results. However, in cases where breast intensity appears to be very similar to the other structures in the image due to noise or field inhomogeneities, a thresholding-based method may fail to segment the breast region. Giannini *et al.* [4] developed a method based on anatomical
100 features of the pectoral muscle, which is detected given the assumption that the average muscle intensity is lower than that of fat within the breasts but higher than air in the lungs. Firstly, Otsu's thresholding method was used to separate the skin and breast parenchyma from internal and external air and other low-intensity areas. Secondly, a central point (initial point) of the breast boundary
105 is determined and, to estimate the pectoral muscle boundary, the method selects a pair of vertical points for each column that maximises the difference of gradient. Subsequently, this process is repeated until all corresponding points are

covered. However, although this method works well in cases where the breast region is separated clearly from the pectoral region, if the region between the
110 pectoral and breast boundary has a similar appearance or similar intensity to the pectoral region the method may fail to find the pectoral boundary due to insufficient or absent gradient information.

Wang *et al.* [3] used a Hessian-based filter call a ‘sheetness’ filter to analyse the local geometrical structure in the image. Their method assumes that the
115 pectoral boundary has a similar appearance to sheet-like structures and this characteristic can be captured by tuning the parameters of Hessian-based filters. After employing ‘sheetness’ filters, only strong responses were retained using a thresholding value and false positives were removed using a connected component filter. This method may suffer from problems similar to the method
120 of Giannini *et al.* [4], especially when the breast regions are dominated by fatty tissue rather than dense tissue. Another study in breast MRI segmentation was conducted by Rosado-Toro *et al.* [6] using k -means++ and dynamic programming by exploiting the contrast properties in the fat and water images generated by a fat-water imaging method using the radial gradient- and spin-
125 echo (RADGRSE) technique. Dynamic programming is used to estimate the pectoral muscle boundary from the axial fat-image and the k -means++ clustering algorithm was employed to segment the breast region. Finally, both results are combined to get the segmentation result.

The proposed method of Gubern-Mérida [5] was developed to automatically
130 capture breast density. In the breast segmentation phase, firstly image normalisation was performed to correct intensity inhomogeneities. Subsequently, a 3D probabilistic atlas-based approach was used to separate the breast from the air background. A morphological dilation filter is then applied to remove the skin between the background and the breast. In contrast, the pectoral muscle
135 boundary was estimated in a 3D model based on the location of the sternum. A coronal plane was defined at 2cm posterior from the sternum landmark and excluded all the voxels which are posterior to this plane. Wu *et al.* [10] proposed a method based on edge-enhancing filters and an edge linking algorithm

to estimate the chest wall in a sagittal view.

140 In a recent study, Thakran *et al.* [7] proposed a solution for chest wall estimation using multi-parametric MR images. The authors used T2-Weighted (W), T1-W and Proton Density(PD)-W without fat saturation images with an automatic landmarks detection technique based on operations like profile screening, Otsu thresholding, morphological operations and empirical observation.

145 Milenković *et al.* [8], developed a fully-automated method in axial MR images based on the edge map (EM) obtained by applying an adaptive Gabor filter which initialise its parameters according to the local texture for detecting non-visible transitions between different tissues intensities. Subsequently, the shortest-path search technique in conjunction with a novel cost function is used to estimate the location of the pectoral muscle boundary. Fooladivanda *et*

150 *al.* [9] used an intensity-based operation to estimate the location of the breast chest wall boundary. Based on shape and textural features, the support vector machine (SVM) is used to determine the connectivity of fibroglandular tissue to the chest wall. Finally, the initial boundary is refined using the geometric shape

155 of the chest region, which is obtained by an atlas-based segmentation method. Finally, Jiang *et al.* [11] employed dynamic programming to trace the boundary of the chest wall starting from the middle slice and limit the search range using a Gaussian function.

2.2. Active Contour Models

160 ACMs are among the most popular segmentation techniques used in many different applications. In medical image analysis, the ACM has been widely used for the segmentation of brain and bone MR images, breast mammograms and retinal images. In this section, we briefly review several ACMs and their variations by dividing them into four categories, namely region-based active

165 contours, edge-based active contours, level set models and hybrid models. We refer the reader to the study conducted by Lee [21] for more variations of ACM.

The study of Kass *et al.* [22] developed a model called “United Snakes” which aims to combine the best features of the various snake techniques, hence

providing more flexibility and minimum user interaction. Ciecholewski [23] developed an AC model using an inflation/deflation force with a damping coefficient function to accurately estimate weak boundaries or edges in noisy regions. 170 Álvarez *et al.* [24] developed an AC model based on morphological operators in conjunction with the Partial Differential Equation components, whereas Ferrari *et al.* [6] developed an adaptive active deformable contour model (AADCM) 175 depending on the magnitude and direction of the image gradient. Wirth *et al.* [25] employed an AC model based on a Greedy algorithm which considers the energy from continuity, curvature and image gradient at each point. Miller *et al.* [26, 27] developed a model that firstly refined the estimated object’s boundary by minimising the energy function followed by finding its actual boundary by 180 taking account of the local contour curvature of the model and image features. This process was repeated discretely until the model reached an equilibrium state where velocity and acceleration are zero for each vertex.

Chan and Vese [28] developed an AC model based on techniques of curve evolution, the Mumford-Shah segmentation technique and level sets. The authors 185 proposed a stopping function based on Mumford-Shah segmentation techniques instead of a gradient-based function, which enables the model to detect objects not defined by the gradient. Later, Li *et al.* [29] proposed a robust level set method that can deal with intensity inhomogeneities using a local clustering criterion function which is based on the local intensity clustering property. Zhang 190 *et al.* [30] also proposed an AC model which attempts to deal with intensity inhomogeneities by introducing a local image fitting (LIF) energy function based on the local image information which minimises the difference between the fitted image and the original image. The LIF function is used to evolve the level set function and it is regularised with a novel Gaussian kernel filtering after each 195 iteration in order to enhance the smoothing capacity.

Belaid *et al.* [31] used local phase and local orientation derived from the monogenic signal for the evolution of the level set approach to segment the left ventricle in ultrasound image. Furthermore, they used Cauchy kernels, instead of the commonly used log-Gabor, as pair of quadrature filters for the feature

200 extraction. In another study, Khadidos *et al.* [32] proposed a weighted level
 set based on local edge features applied on medical image segmentation. The
 authors used objective energy function to determine the weight of the level
 set based to their relative importance in detecting boundaries. Zhang *et al.*[33]
 introduced a reaction-diffusion into level set evolution which eliminates the com-
 205 plex and costly reinitialisation procedure. Experimental results show that the
 method produced very good performance on boundary antileakage.

Another variant of AC model is developed by Estellers *et al.* [34] based on
 the geometric representation of images as 2D manifolds embedded in a higher
 dimensional space. The method is a combination of active contour without
 210 edges of Chan and Vese [28] and geodesic active contours of Caselles *et al.* [35].
 Whilst Chan and Vese [28] and Caselles *et al.* [35] proposed methods based
 on region and edge-based features, respectively, Estellers *et al.* [34] developed
 a function that is able to also exploit the alignment of the neighbouring level
 sets to pull the contours to the right position resulting robust to local minima
 215 and less sensitive to initialisation. Zhou *et al.* [36] used a similar approach
 combining region and edge information for the active contour model evolution
 based on local intensity.

In our work we use the geodesic active contour model (GACM) of Caselles
et al. [35]. We refer the reader to Section 3.3 for our motivation in using
 220 this method. The typical approach of edge-based ACM deforms the initial
 contour iteratively towards the boundary of an object by minimising the energy
 function which controls the smoothness of the curve (internal energy) and the
 tendency of the curve towards the desired boundary (external energy) [35]. In
 contrast, a typical geodesic ACM deforms the initial contour iteratively towards
 225 the boundary of an object by minimizing the distance curve in a Riemannian
 space derived from the image [35]. Since both models deform iteratively, the
 number of iterations (i) is crucial to avoid under- or over-segmentation.

3. Methodology

Figure 1 shows a graphical overview of the proposed method used in this study which consists of three main phases. After pre-processing using the me-

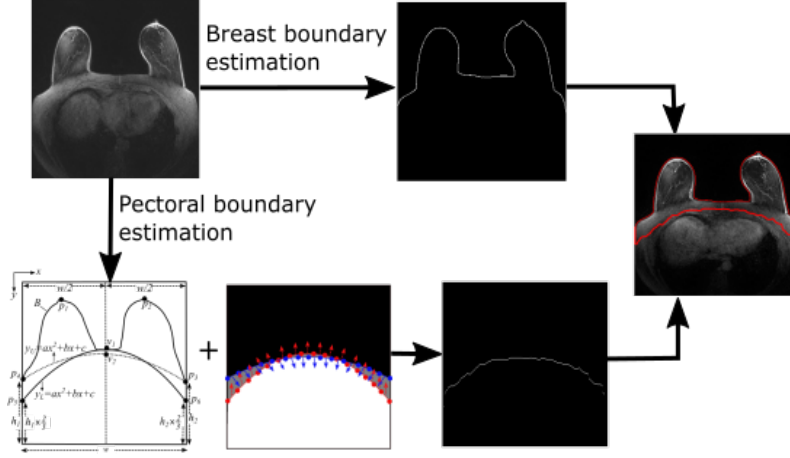

Figure 1: A graphical illustration of the proposed method.

230

dian filter and adaptive histogram equalisation [37], the first phase estimates the breast boundary based on the best edge features using a combination of Otsu's thresholding [38] and Canny's edge detection method. The second phase is to estimate the pectoral breast boundary using the 2D breast model in conjunction with the ACM of Caselles *et al.* [35]. Finally, both estimated boundaries are smoothed and combined to separate the breast region from the pectoral muscle and the air background.

235

3.1. A generalised 2D Breast Model

To develop a generalised 2D breast model, it is important to identify important landmarks and a general shape (in the axial plane) of the breasts in MR images. For this purpose, we took 30 MRI slices from a patient and performed an image fusion operation using $I_o = I_1 + I_2 + I_3 + I_4 + \dots + I_n$ to generate a new fused image (in our case $n = 30$). Due to the small number of data we selected only one patient (30 slices) so that we can maximise the number of patients

240

245 included in the testing dataset. This process is repeated for each corresponding
 manual annotation provided by one of the authors, yielding two images, namely
 a combined MR image (I_o) and a combined manual annotation image (I_m).
 Note that there is no selection criteria in choosing the patient when generating
 the 2D breast model. Any patient can be chosen because breast structures are
 250 similar across patients. The purpose of doing this is to get a general shape of
 a breast structure in a 2D axial MR image. However, for slice selection it is
 recommended to take the middle slices as these slices contain the most visible
 shape of the breast and chest wall boundaries. **The slice selection refers to the
 process of choosing a set of images from the middle slices in order to construct
 255 a summed image (I_o).**

Figure 2 shows a general overview used to construct the 2D model for breast
 appearance in MR images. The images I_o and I_m (see figure 3.2) enable us
 to identify important features of the breast and we use empirical observation
 knowledge to model the general appearance of the breasts in MR images.

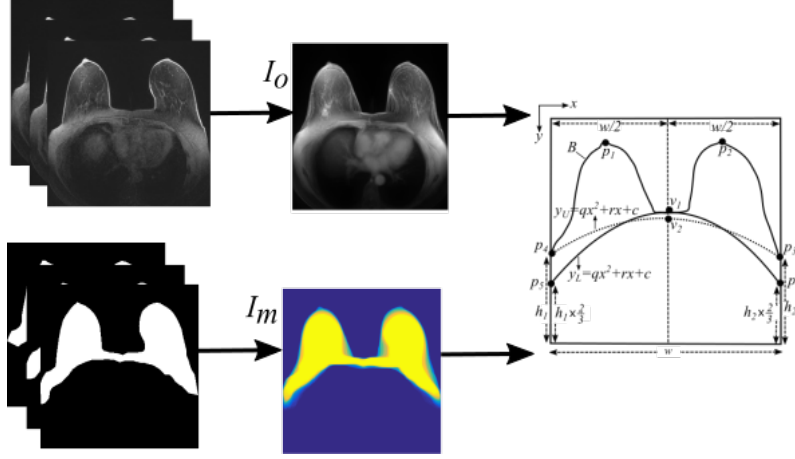

Figure 2: A work-flow for modelling the breast appearance in MR images

260 Figure 3.2 shows image I_m (left) and our 2D breast model (right). Let
 B be the estimated breast boundary (see Figure 3.2) represented as a set of
 coordinate points, hence $B = \{(x_1, y_1), (x_2, y_2) \dots (x_{max}, y_{max})\}$ where x and y

are the row and column coordinate respectively. Now let B_x and B_y contain all the x -coordinate and y -coordinate points in B . Based on I_m , we identified the following characteristics:

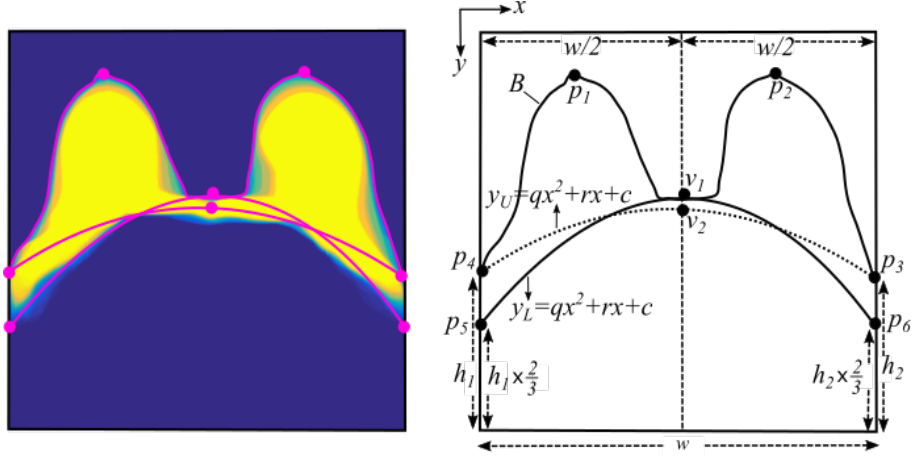

Figure 3: A graphical illustration for the 2D model of the breast appearance

1. Each breast is located in half of the width (w) of the image.
2. The breast boundary contains two peaks. The first peak (p_1) can be captured by taking the highest point in the first half of the image (left side of the MR image) and the second peak (p_2) is the highest point in the second half of the image (right side of the MR image) as defined in equations 1 and 2.

$$p_1 = (B_x(l_{B_y^{min}}^{left}), \min(B_y(1 : \#B_y/2))) \quad (1)$$

$$p_2 = (B_x(l_{B_y^{min}}^{right}), \min(B_y(\#B_y/2 + 1 : end))) \quad (2)$$

where $l_{B_y^{min}}^{left}$ and $l_{B_y^{min}}^{right}$ are the location of the minimum value of B_y in the first and second halves of the image, respectively, where $\#B_y$ is the number of elements of B_y .

3. The breast boundary has a global valley point (v_1) which is the lowest

point on B between p_1 and p_2 defined using the following equation

$$v_1 = (B_x(l_{B_y^{max}}^{middle}(p_1 : p_2)), \max(B_y(p_1 : p_2))) \quad (3)$$

where $l_{B_y^{max}}^{middle}$ is the location of the maximum value of B_y from p_1 to p_2 ;

4. The pectoral boundary can be approximated using the following quadratic equation

$$y_U = qx^2 + rx + c \quad (4)$$

280 This is the dotted curve in the right image of Figure 3.2. This equation can be solved by substituting coordinates of p_4 , v_2 and p_3 into the quadratic equation. All points can be calculated using the following equations

$$p_3 = (B_x(end), B_y(end)) \quad (5)$$

$$p_4 = (1, B_x(1)) \quad (6)$$

$$v_2 = (v_1^x, v_1^y + d) \quad (7)$$

where v_1^x is the x -coordinate of v_1 and $v_1^y + d$ is the y -coordinate of v_1 with respect to parameter d , which is the vertical distance between v_1 and v_2 .

285 Note that from equations 5 and 6 both p_3 and p_4 are the last and first coordinate points in B , respectively. Alternatively, p_3 is a point in B with the maximum x -coordinate located in the second half of the image (right side), whereas p_4 is a point in B with minimum x -coordinate located in the first half of the image (left side).

- 290 5. The chest wall can be approximated using the following quadratic equation

$$y_L = qx^2 + rx + c \quad (8)$$

This equation can be solved by substituting coordinates of p_5 , v_1 , and p_6 into the quadratic equation. All points can be calculated using the following equations

$$h_1 = p_4^y - y_{max} \quad (9)$$

$$h_2 = p_3^y - y_{max} \quad (10)$$

$$p_5 = (1, p_4^y + (h_1/3)) \quad (11)$$

$$p_6 = (1, p_3^y + (h_2/3)) \quad (12)$$

where y_{max} is the height of the image. Note that the y -coordinates for p_5 and p_6 are estimated to be about 30% below the y -coordinates of p_4 and p_3 , respectively. This is based on our observation in I_o and I_m where the majority of the left and right sides of the pectoral muscles are located above this boundary (y_L).

At the end of this process, our 2D breast model can be seen in the right image of Figure 3.2. This model presents the general shape appearance of the breast in MR images. In Sections 3.2 and 3.3 we will show how the model can be used as a ‘template’ to identify important landmark points along the breast boundary, yielding a solution for curves y_U and y_L .

3.2. Breast Boundary Estimation

In this section, we will explain how the breast boundary which is the B curve in the 2D model can be determined using a simple edge detection technique. Subsequently, we will show how the model can be used to identify important landmark points along the B curve. For breast boundary estimation we employed Otsu’s thresholding [38] and Canny edge detection to get all possible edge candidates (middle image in Figure 4). Subsequently, we retain the top

three longest edges (fourth image in Figure 4) from the binary image and delete all other edges. Note that selecting the top five or more is possible, but in our case we found that all edges representing the breast boundaries can be captured by taking the top three longest edges. Finally, we select the edge which has the smallest y-coordinate point as it indicates the location of the breast boundary that separates the breast from the air background. Figure 4 shows the step by step process in finding the breast boundary. Note that the edge detected along the breast boundary in the right-most image represents the B curve in the 2D model. Using the 2D model in Figure as a ‘template’ we can identify other landmarks along the breast boundary such as the P_4 , P_1 , v_1 , P_2 and P_3 . Subsequently, the coordinate information of these points will be used to solve curves y_U and y_L .

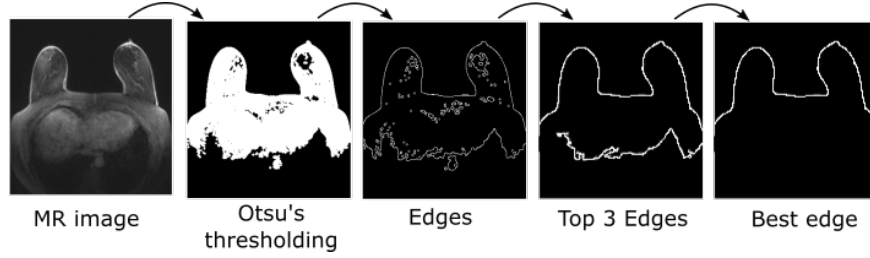

Figure 4: A graphical illustration for the breast boundary estimation.

3.3. Pectoral Muscle Boundary Estimation

In our case, the initial contours are the two quadratic equations (defined y_U and y_L in the previous section) are denoted as y_U^0 and y_L^0 where the desired boundary is the pectoral muscle boundary. In this section we use the notation curve as $\mathcal{C}(q)$ to cover y_U^0 and y_L^0 for simplicity. Note that q is the arch length parameterisation. \mathcal{C}_0 and \mathcal{C}_i represents the initial contour and the contour at i^{th} iteration. Let $\mathcal{C}(q) : [0, 1] \rightarrow \mathbb{R}^2$ be parameterised planar curve. The classical edge-based snake approach [39] minimises the energy of curve \mathcal{C} at i^{th} iteration

by computing the following equation:

$$E(C_i) = p \int_0^1 |(C'_i(q))|^2 dq + \lambda \int_0^1 |(C''_i(q))|^2 dq - b \int_0^1 |\nabla I(C_i(q))| dq \quad (13)$$

where p , λ and b are the smooth factor, weight and contraction bias, respectively. The first two terms (note that C'_i and C''_i are first and second derivative, respectively) control the smoothness of the contours to be detected (internal energy), while the third term is responsible for attracting the contour towards the object in the image (external energy) [39, 35]. In contrast, the GACM minimises the energy of curve \mathcal{C} at i^{th} iteration using the following equation:

$$E(C_i) = p \int_0^1 |C'_i(q)|^2 dq + b \int_0^1 g(|\nabla I(C_i(q))|)^2 dq \quad (14)$$

where $g(|\nabla I(C_i(q))|)^2$ is a function that controls the \mathcal{C} attraction toward lines and edges. Note that $g : [0, \infty) \rightarrow \mathbb{R}^+$ is a decreasing function such that $g(r) \rightarrow 0$.

Therefore

$$g(r) = \frac{1}{1 + |\nabla I(C_i(q))|^2} \quad (15)$$

We employed the GACM of Caselles *et al.* [35], which is a variant of edge-based ACMs, in conjunction with our 2D breast model to estimate the pectoral muscle boundary. Our motivations in using GACM are three-fold:

1. GACM does not depend on curve parametrisation, which means the curve deformation is not restricted to curve parameters. Other edge-based ACMs such as ‘snakes models’ are usually parametrised using B-splines which constrain the curve deformation to a certain shape [35]. In our case, curve parametrisation is not needed anyway because the initial curves (e.g. y_U^0 and y_L^0) are determined automatically based on the location of p_3 , p_4 , p_5 , p_6 , v_1 and v_2 .
2. GACM is robust in handling topology changes in the image whereas most of the edge-based ACMs require topology-handling procedures [35, 40].

3. Region-based ACMs usually require segmentation techniques which can be very difficult to cluster due to similar intensity between the lower region of the breast and the pectoral muscle. In fact, the clustering process is time consuming because every corresponding point within the breast region is taken into account. In comparison, GACM computes only the neighbourhood points along the contour [40].

One of the key factors in using edge-based ACMs successfully is the placement of the initial contour, which must be close to the actual boundary. For this purpose, we used the knowledge from our 2D model to estimate the initial contour. Based on the breast contour defined in Figure 4 (leftmost image), we calculate important landmarks/vertexes such as $p_1, p_2, p_3, p_4, p_5, v_1, v_2$, etc. Once all coordinate points for these vertexes were identified, we can define y_U^0 and y_L^0 by substituting each vertex's x - and y -coordinate into the corresponding equation (e.g. y_U and y_L).

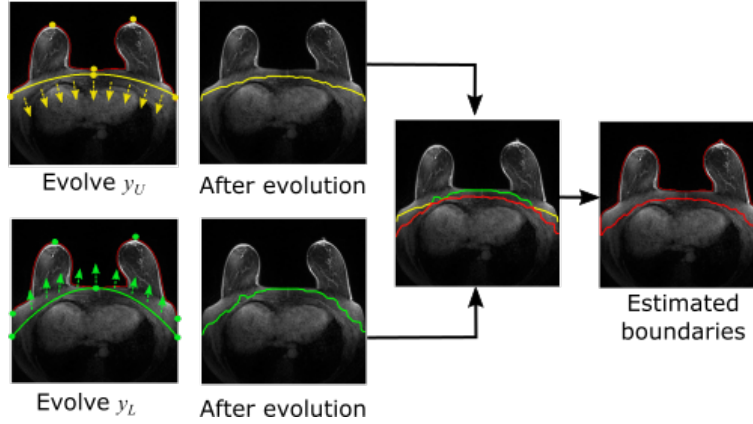

Figure 5: A work flow graphical representation for pectoral muscle estimation. The arrow directions in the leftmost images show the tendency of the initial contour to grow.

Figure 5 shows the steps involved in estimating the pectoral muscle boundary. Using the GACM [35], all coordinate points in y_U^0 (yellow line in Figure 5) and y_L^0 (green line in 5) are evolved separately using GACM. This means the GACM was run twice independently, firstly using y_U^0 with deflation a force

followed by y_L^0 with an inflation force. Both forces can be obtained by setting
 different values of the contraction bias parameter (b). This parameter controls
 the tendency of the contour to grow outwards (inflation) or shrink inwards (de-
 deflation) with a typical value between -1 to 1, where a positive value means the
 375 contour tends to grow outward (inflate). In our case, using these forces en-
 sure the model is able to capture the upper boundary of the pectoral muscle
 and boundary around the chest wall. Therefore, in our case, we set $b = 1$ and
 $b = -1$ when evolving y_L^0 and y_U^0 using the GCAM, respectively. Subsequently,
 after contour evolution, both y_L^0 and y_U^0 were combined and the lowest points
 380 in y_L^0 and y_U^0 representing the estimated pectoral boundary (see the rightmost
 image in Figure 5). Finally, we smooth the estimated pectoral boundary using
 a moving median filter to remove outliers.

3.4. Materials and Datasets

To test the performance of the proposed method, our first dataset was down-
 385 loaded from the National Biomedical Imaging Archive (NBIA) [41] under the
 Quantitative Imaging Network Collection (QIN) of breast Dynamic Contrast
 Enhanced (DCE) MRI [42]. The DCE-MRI data was collected from Oregon
 Health & Science University and covers 10 patients which were acquired using
 a Siemens 3 Tesla system with Syngo MR B17 software. DCE-MRI acquisition
 390 parameters included 10° flip angle, 2.9/6.2 ms TE/TR, a parallel imaging accel-
 eration factor of two, 30 – 34cm FOV, slice thickness is 1.39mm and 320×320
 in-plane matrix size. The x and y resolution is 1.06mm and z resolution is
 1.4mm. However, since 30 MRI slices of a patient were used to build the 2D
 breast model, these images were excluded in evaluating the proposed method.
 395 Therefore, the test database consists of 9 patients. The MR scans included in
 the QIN database are all fat-suppressed images which means fatty areas are
 contrast-enhanced making it easier for radiologists to visually identify fatty re-
 gions on each image slice. Both pectoral and breast boundary annotations on
 each image are provided by one of the authors and verified by an expert radiol-
 400 ogist.

The second dataset (our own data) consists of 50 patients of T2-W MRI collected from our clinical partner Hospital General Universitari Valencia and acquired using a Siemens 1.5 Tesla system with Syngo MR A35 software. The T2-W MRI acquisition parameters included 150° flip angle, echo time: $114ms$,
405 repetition time: $3.350 - 5.950ms$, slice thickness is $4mm$ and 1024×1024 in-plane matrix size. The x and y resolution is $0.35mm$ and z resolution is $4.4mm$. Both pectoral and breast boundary annotations on each image are provided by an expert radiologist with more than 10 years experience in reading breast MRI. The method was developed under the MATLAB environment version 9 (2016a)
410 on a Windows 10 operating system with an intel CORE i7 vPro processor.

3.5. Evaluation Metrics

To evaluate the performance of the proposed method we used the following metrics (more details of Jaccard and Dice metrics can be found in [43] and [44], respectively):

$$Jaccard (\ddot{J}) = \frac{|S_I \cap R_I|}{|S_I \cup R_I|} \quad (16)$$

$$Dice (\ddot{D}) = \frac{2|S_I \cap R_I|}{|S_I| + |R_I|} \quad (17)$$

$$Accuracy (\ddot{A}) = \frac{TP + TN}{TP + TN + FN + FP} \quad (18)$$

$$Sensitivity (\ddot{S}) = \frac{TP}{TP + FN} \quad (19)$$

$$Specificity (\bar{S}) = \frac{TN}{TN + FP} \quad (20)$$

415 where TP, TN, FP and FN are true positive, true negative, false positive and false negative, respectively. S_I and R_I are the segmented image produced by the proposed method and the reference image or manual segmentation, respectively. The Hausdorff distance (∇D) [45] is used to measure the ‘closeness’ of two sets of points that are subsets of a metric space. Given two coordinate sets A and B

420 in Euclidean space, the Hausdorff distance can be calculated using the following equation

$$\nabla D = dist_B(A) + dist_A(B) \quad (21)$$

$$dist_B(A) = \sup_{a \in A} dist(a, B) \quad (22)$$

$$dist(a, B) = \inf_{b \in B} d(a, b) \quad (23)$$

where a and b are each points in set A (the boundary of the segmented region) and B (the boundary of the manual annotation), respectively. For all the evaluation metrics used in this study, a higher value indicates better performance; 425 however, for ∇D a smaller value means the estimated boundary is closer to the manual annotation.

4. Experimental Results

This section will first briefly describe the experimental results in Subsections 4.1. Next, we discuss the effects of two parameters in GACM, namely 430 the contraction bias (b) and smoothing (s). We perform a statistical analysis using the t -test by comparing each result with the average result across different thresholds. For example, when comparing accuracy the average result can be computed by summing all accuracies across different threshold values followed by dividing it with the number of thresholds. The t -test approach is 435 used to compare each accuracy produced at a specific threshold value against the average accuracy.

4.1. Quantitative Results

Since the proposed method employed GACM [35], there are several parameters which must be defined, namely vertical distance between v_1 and v_2 (d), 440 the number of iterations for the active contours to evolve (i), contraction bias

(b) which controls the tendency of the contour to evolve inwards or outwards, and a smoothing parameter (s) which controls the smoothness of the contour. The values chosen for these parameters are important in order to get optimal results. Therefore, this section presents the results from all metrics when choosing different values for each parameter. For this purpose, we chose the QIN dataset due to its smaller number of images, hence speeding up the process of parameter selection.

To investigate the effect of i on the proposed method, we conducted an experiment using 30 different values from $i = 5$ to $i = 150$ at intervals of five. Other parameters were set as $d = 10$, $s = 1.0$ and $b = -1$ for y_U^0 and $b = 1$ for y_L^0 . These parameter values were chosen because they produce optimal performance of the proposed method as shown in Figures 6, 7, 10 and 11. Note that each point on the graphs is an average across the 270 images. Figure 6 show the performance variations for all metrics when different numbers of iterations (i) are used for the QIN dataset. It can be observed that both \ddot{J} and \ddot{D} start to decrease when $i > 100$, which indicates that the pectoral boundary was overestimated and maximum results achieved at $i = 100$ for both metrics. The proposed method produced consistent results for values of i between 70 and 100 with $\ddot{J} > 80\%$ and $\ddot{D} > 88\%$. Similar results can be observed in Figure 6 for \ddot{A} and \ddot{S} where consistent results can be obtained using values of i between 70 and 100. However, all metrics started to decrease after $i > 75$ with the best results achieved for \ddot{A} and \ddot{S} at $i = 75$. For metric ∇D , Figure 7 shows that the smallest distance ($\nabla D = 5.71mm \pm 2.64mm$) was obtained using $i = 75$ and increasing the value of i results in a larger difference between the segmentation result and the manual segmentation. Overall, the proposed method produced consistent results across different metrics for values of i between 70 and 100 ($\ddot{J} > 80\%$, $\ddot{D} > 86\%$, $\ddot{A} > 95\%$, $\ddot{S} > 85\%$ and $\bar{S} > 97\%$). In terms of the evaluation of the proposed generalised 2D mathematical model the average distances are $\nabla D = 3.84mm \pm 2.29mm$ and $\nabla D = 3.98mm \pm 2.38mm$ for the QIN and our own datasets, respectively. The evaluation was measured using the Hausdorff Distance for each of the estimated breast boundary with its associated ground

truth.

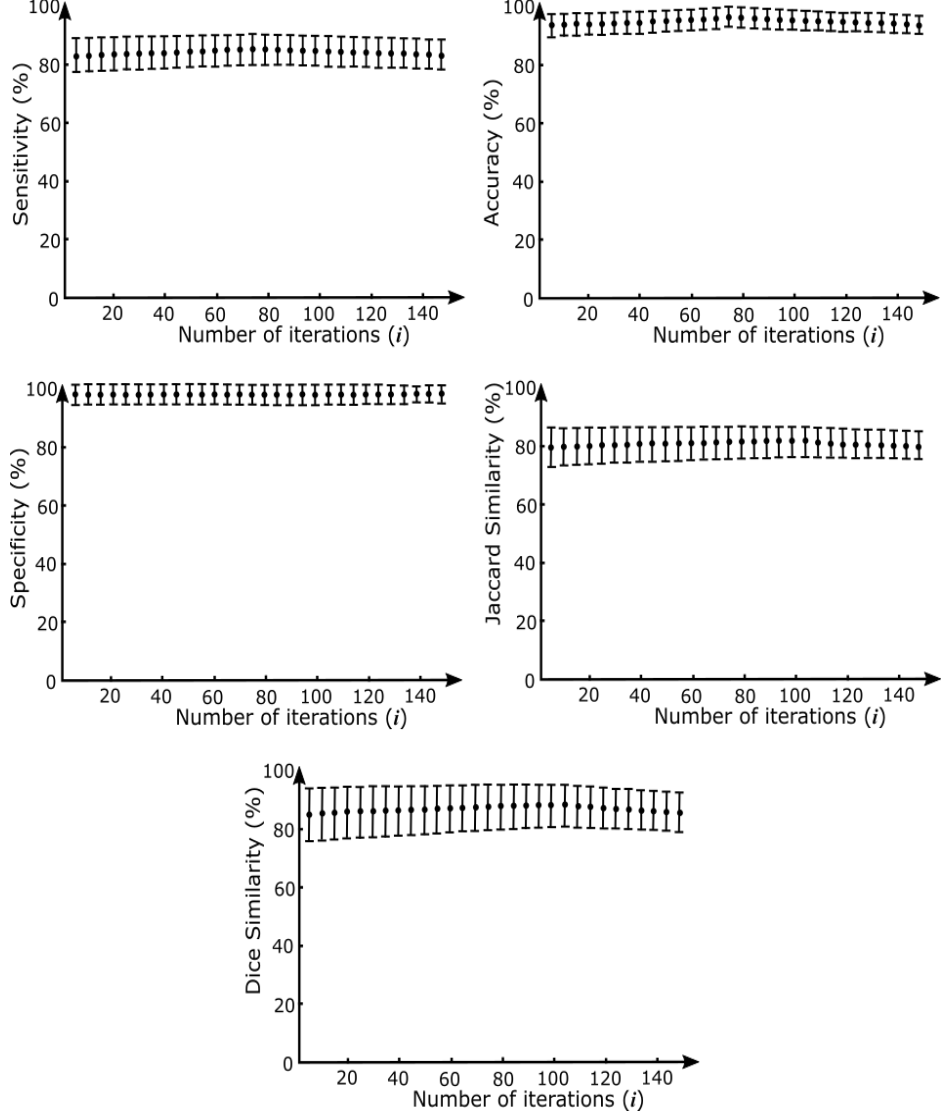

Figure 6: Performance variation of metrics \check{J} and \check{D} , \check{A} , \check{S} and \bar{S} with standard deviation using a different number of iterations (i) for the QIN dataset

We also tested the effect of the vertical distance between v_1 and v_2 by using the following set of values for d : $\{5, 10, 15, 20\}$. In this experiment, we set

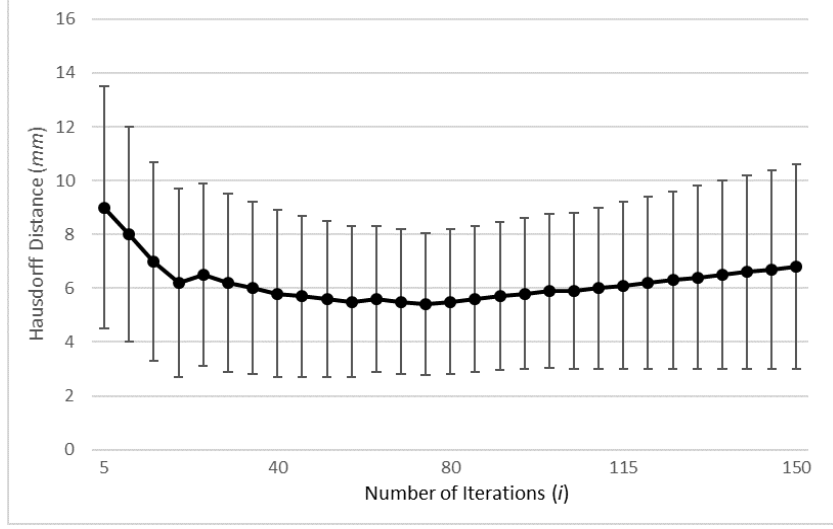

Figure 7: Performance variation of metric ∇D with standard deviation using a different number of iterations (i) for the QIN dataset.

the other parameters as follow: $i = 100$, $s = 1.0$, $b = -1$ for y_U^0 and $b = 1$ for y_L^0 . Table 1 shows quantitative results for the proposed method when using different values of d . In general, the method produced better results using $d = 5$ and $d = 10$ than for $d = 15$ and $d = 20$. This is because locating v_2 too far away from v_1 results in y_U^0 being closer to the chest wall instead of the pectoral muscle (hence, it tends to move closer to the chest wall instead). From the four different values of d tested, the results in Table 1 suggest that $d = 5$ or $d = 10$ produced the best results across the different metrics.

Figure 8 shows examples of segmentation results with good values across different evaluation metrics. The left-hand, middle and right-hand columns are the original, ground truth (manual segmentation in binary image) and the segmentation results of the proposed method, respectively. Evaluation metrics are presented to the right of each row. The red and green lines indicate the breast and pectoral muscle estimation, respectively. Both quantitative and qualitative evaluation in Figure 8 shows that the proposed model is robust in conjunction with GACM to estimate both breast and pectoral muscle boundaries. Examples

Table 1: Quantitative results using different values of d (the vertical distance between v_1 and v_2 in Figure 3.2) for QIN dataset.

d	$\ddot{J}(\%)$	$\ddot{D}(\%)$	$\ddot{A}(\%)$	$\ddot{S}(\%)$	$\bar{S}(\%)$	$\nabla D(mm)$
5	80.8 ± 6.7	89.3 ± 4.4	96.3 ± 1.4	88.1 ± 4.9	97.8 ± 2.1	6.2 ± 2.6
10	80.9 ± 5.9	89.4 ± 3.8	96.2 ± 1.2	86.2 ± 6.2	98.4 ± 1.8	6.2 ± 2.6
15	79.4 ± 6.6	88.3 ± 4.4	95.3 ± 1.4	83.2 ± 8.2	97.9 ± 2.4	6.6 ± 2.7
20	76.6 ± 7.9	86.5 ± 5.5	94.2 ± 1.9	79.5 ± 9.3	98.1 ± 1.4	7.2 ± 2.9

in Figure 8 show different variations in terms of shapes and textures of the breast. In the second and fifth row, the pectoral muscle is almost invisible due to similar intensities between the breast region and the pectoral muscle, where the proposed method managed to achieve $\ddot{J} = 89.6\%$ and 86.3% , respectively. In the fourth row, although the orientation of the breast is slightly to the right, the proposed method achieved $\ddot{J} = 83.2\%$ and $\ddot{D} = 90.8\%$. Figure 9 presents examples of estimated breast (red line) and chest wall (green) boundaries taken from the second dataset (our own dataset). All examples show good results in estimating both boundaries.

4.2. The Effect of Contraction Bias

In the proposed method, two contours (y_L^0 and y_U^0) were employed each using different forces (inflation and deflation) which were controlled by the parameter b . To investigate the effect of b , we conducted an experiment by varying its values from $b = 0.1$ to 1.0 (inflation) and $b = -0.1$ to -1.0 (deflation) for y_L^0 and y_U^0 , respectively, at intervals of 0.1 . The effects on the performance as presented in Figure 10 were measured for \ddot{J} , \ddot{D} , \ddot{A} , \ddot{S} and \bar{S} . Nevertheless, it can be observed that the performance of the proposed method improved slightly ($\approx 1\%$) for metrics \ddot{J} , \ddot{D} and \ddot{S} from $b = 0.1(-0.1)$ to $b = 0.6(-0.6)$, with no further changes when $b > 0.6(< -0.6)$. In our study we chose $b = 1.0(-1.0)$ as default values for ease of numerical calculation. Experimental results suggest that there is no statistical significant of improvement for all evaluation metrics across the

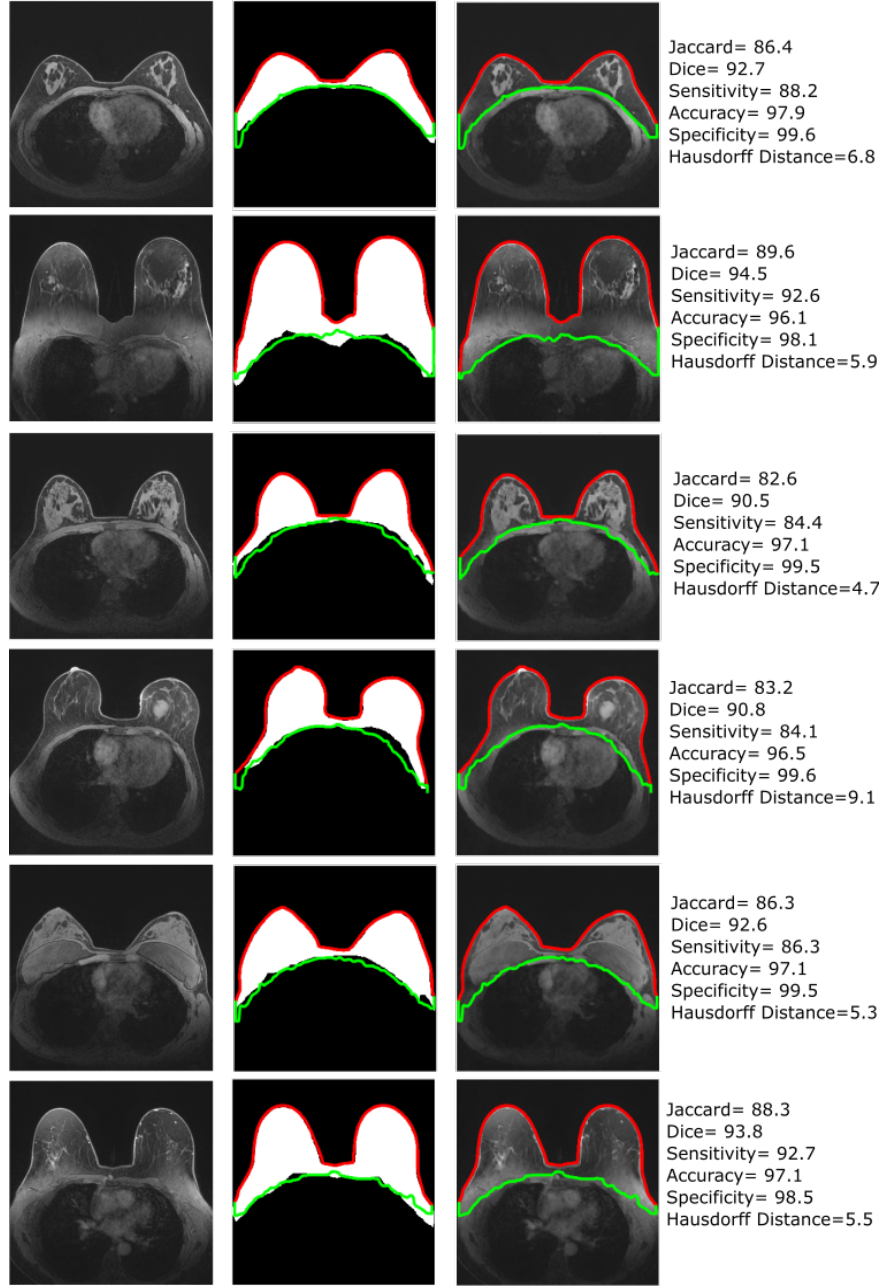

Figure 8: Example segmentation results for breast (red) and pectoral muscle (green) boundary estimation with high \tilde{J} and \tilde{D} more than 80% taken from the QIN dataset.

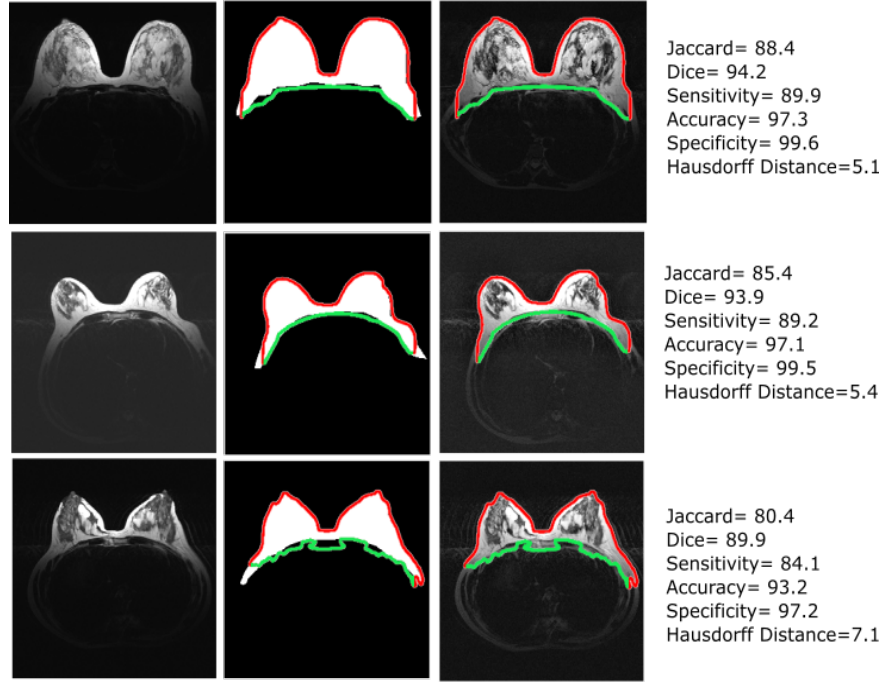

Figure 9: Example segmentation results for breast (red) and pectoral muscle (green) boundary estimation with high \check{J} and \check{D} more than 80% taken from our dataset.

values of b (at $p < 0.01$) with $p = 0.0507$. The p value was computed using t -test comparing each result with the average result across different parameter values. This suggests that the results are very consistent regardless of the (b) value (variation results are from 0.1% to 0.7%).

4.3. The Effect of Smoothing Parameter

In addition, we were also interested to know the effect of parameter s in our study which controls the degree of smoothness or regularity of the contour of the segmented regions (in our case it is the pectoral boundary). Using a large value of s produces smooth contours but may miss finer details, whereas a small value will produce irregular contours but allow finer details to be captured. We conducted an experiment by varying the values of s from 0.1 to 1.0 at increments of 0.1. Figure 11 shows the results across different metrics which indicate that

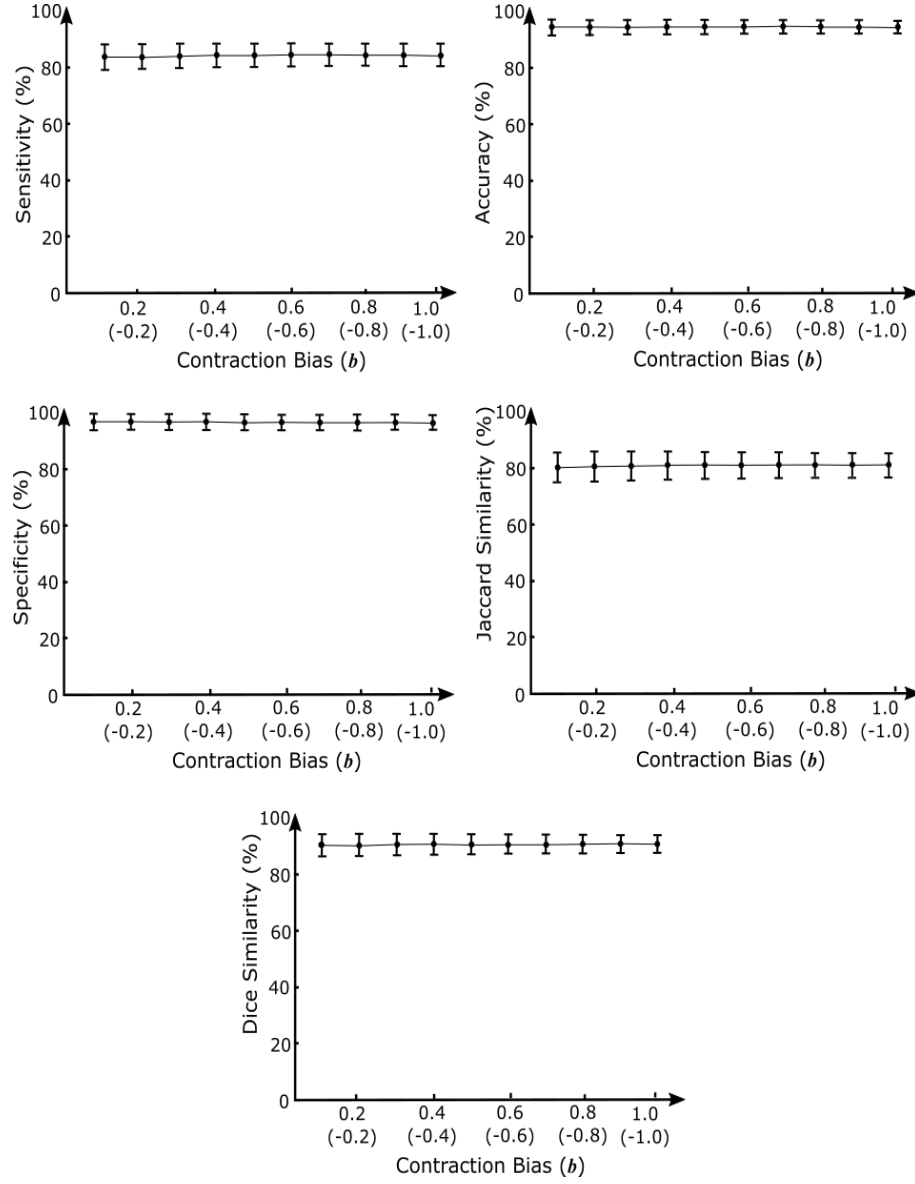

Figure 10: Performance variation of metrics \ddot{J} , \ddot{D} and \ddot{A} , \ddot{S} and \bar{S} with standard deviation using different values of contraction bias (b) for the QIN dataset. Note that the x- axis has positive and negative values for y_L^0 and y_U^0 , respectively. Note that small variations on performance indicate consistency across different values of b .

the smoothing parameter does not have a significant effect on the performance.

525 This may be due to (a) the use of the median filter to smooth the pectoral
boundary in the post-processing phase and (b) most pectoral boundaries having
a smooth appearance resulting in a smooth contour. For the ease of numerical
calculation, we used a default value $s = 1.0$. Once again, we found $p = 0.0507$
which indicates no statistical significant improvement for all evaluation metrics
530 across different values of s at $p < 0.01$ (variation results are from 0.1% to 0.6%).

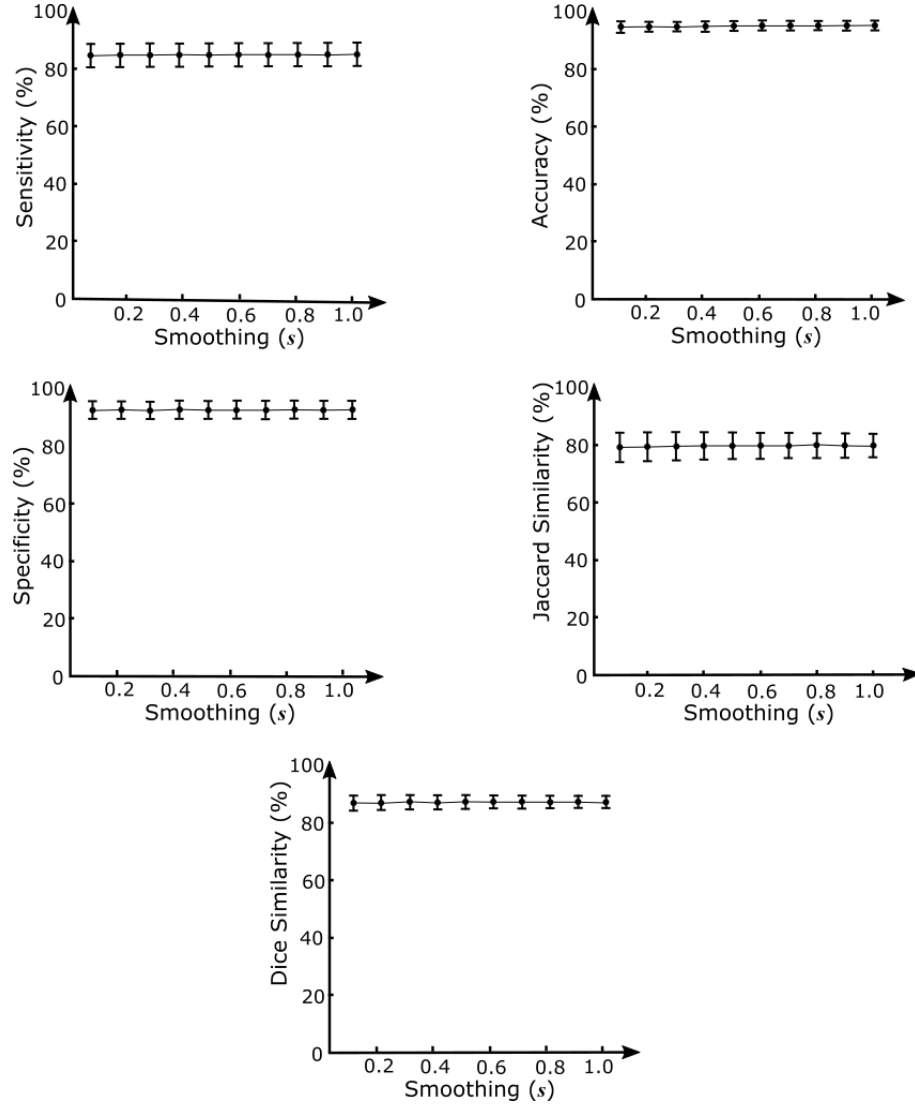

Figure 11: Performance variation of metrics \tilde{J} , \tilde{D} (left graph), \tilde{A} , \tilde{S} and \tilde{S} (right graph) with standard deviation using different values of smoothing (s) for the QIN dataset. Note that small variations on performance indicate consistency across different values of s .

5. Discussion

In this section, we present some examples of over-estimated and under-estimated results and explain our hypotheses why the proposed method unable

to estimate those boundaries correctly. In addition, we will also present some
 535 segmentation results using a single active contour model, discuss the computa-
 tional efficiency, compare the performance qualitatively of the proposed method
 with the existing methods in the literature, identify study limitations and dis-
 cuss future directions.

5.1. Over-estimated and Under-estimated Results

540 Figure 12 shows examples with over-estimated and under-estimated pectoral
 boundaries. From our qualitative analysis, we found that it is harder for the
 proposed method if the breast area is small (e.g. first row) or the pectoral
 muscle is located too low in the image (e.g. second row). Our explanation for
 the first behaviour is that when the breast region is too small this affects the
 545 placement of v_1 and v_2 (hence, v_2 is mostly placed in the area of the pectoral
 muscle or chest wall). On the other hand, when the pectoral muscle is located
 too low in the contour y_L^0 the algorithm is likely to fail to capture it because
 this contour uses an inflation force and hence tends to evolve upwards. As a
 result, the boundary is under-estimated as shown in the second row of Figure
 12.

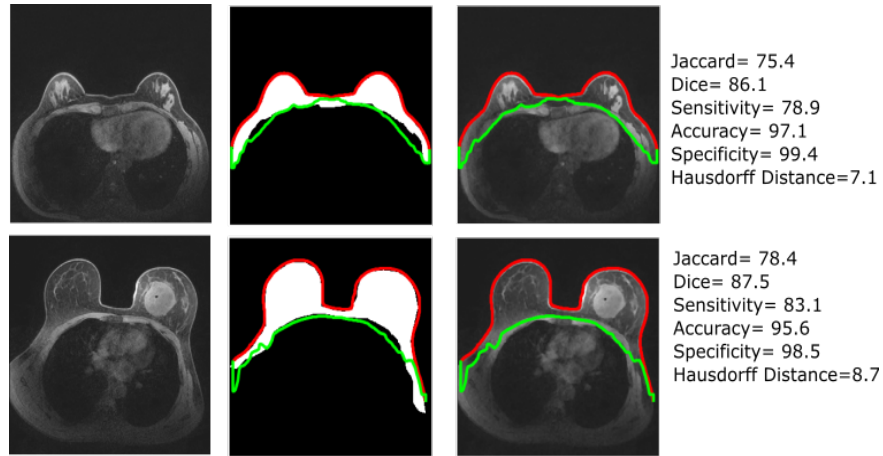

Figure 12: Example of segmentation results for breast (red) and pectoral muscle (green)
 boundary estimation with $\tilde{J} < 80\%$ taken from the QIN dataset.

550

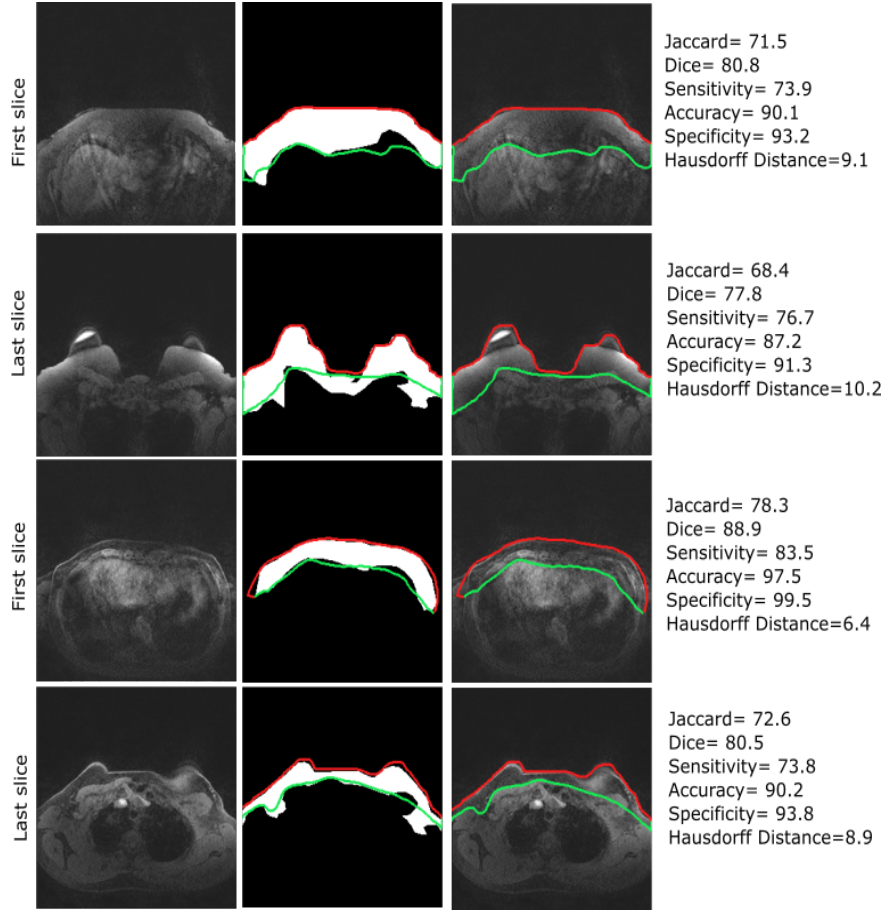

Figure 13: Example of segmentation results for breast (red) and pectoral muscle (green) boundary at the first and last slices taken from the QIN dataset.

Figure 13 shows examples of segmentation results at the first and last slices. It can be observed that the proposed method is unable to find the chest wall accurately due to invisible appearance of the boundary. However, since the subsequent direction of our study is to perform region/pixels classification within the breast region to find malignant regions; precise segmentation on these slices are less important because most malignant regions are visible within the middle slices. In addition, radiologists often use middle slices when assessing MR/CT scans rather than the first and last slices. The main reason for this is because

most of the anatomical landmarks are more visible within the middle slices
 560 whereas the first and last slices usually do not contain malignant regions (or
 anatomical landmarks are obscured).

5.2. Segmentation Results using a Single Active Contour

In this section, we present segmentation results using an active contour to
 estimate both breast and chest wall boundaries simultaneously as well as using
 565 a single active contour to find the breast and chest wall separately. Note that
 the parameter values of $b = 1.0$ and $s = 1.0$ are the same for all experiments.
 Based on our experimental results and experience, using a single active contour
 usually fails to estimate both boundaries (or one of those boundaries) due to:

1. Noise can appear in the air-background (the upper side of the image in
 570 Figure 14) which can significantly affect the contour evolution if it starts
 from the the upper images moving towards the breast boundary. Hence,
 the contour evolution may need a larger number of iteration to find the ac-
 tual boundary (which reduces the computational efficiency of the method).
 We show an example of this case in Figure 14 where the active contour
 575 needs 400 iterations before it can find the actual breast boundary (ap-
 proximately 6 seconds) whereas our model took less than a second.
2. Strong appearance of other anatomical regions such as the liver, heart
 and lung can also influence contour evolution when finding the chest wall
 boundary as it tends to spread to that organ's region. We show an example
 580 in Figure 15 where the contour starts from the mask region (very close
 from the chest wall) and from $i = 50$ to $i = 200$ the contour evolution
 tends to spread to the other region.
3. A single active contour can't always track both boundaries at once be-
 cause the chest wall boundary sometimes obscure or attach with the
 585 lung/heart/liver. We show an example in Figure 16 where the chest wall
 is obscure and has similar intensity/appearance with the heart and liver.
 First, we feed the active contour using Mask 1 (lower boundary is close to

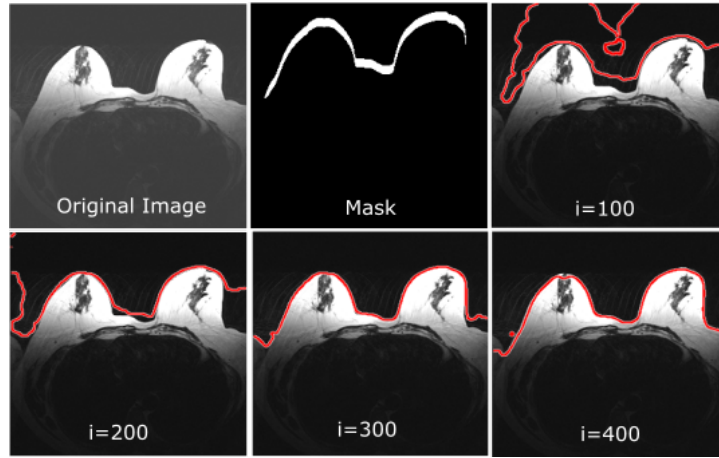

Figure 14: Contour evolution using different number of iterations on a noisy image.

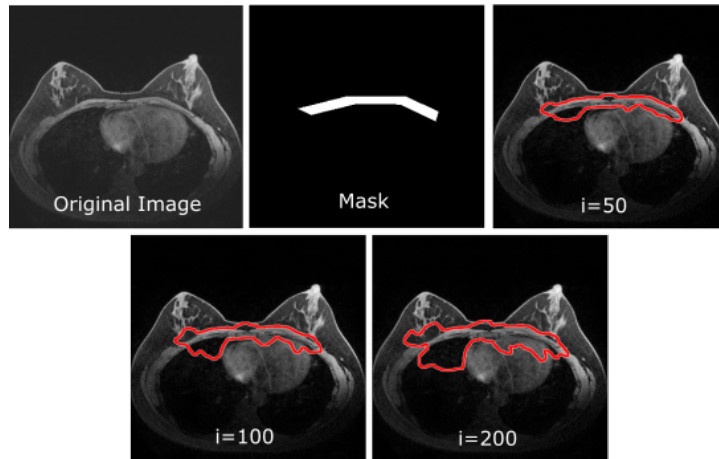

Figure 15: Contour evolution using different number of iterations on an image with strong appearance of the lung, liver and heart regions.

the chest wall boundary but away from the breast boundary) and second we feed the active contour using Mask 2 (where the upper boundary is located very close from the breast boundary but the masks base is away from the chest wall boundary). It can be observed that the contour evolution fails to find the chest wall and breast boundaries accurately and segmented the other parts of the image (liver/heart) in both experiments.

In comparison, our proposed method can find the chest wall boundary close to the actual boundary.

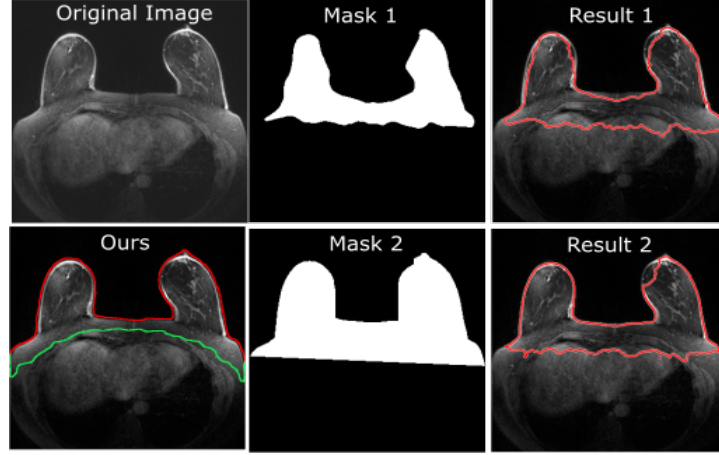

Figure 16: Using a single active contour to estimate both breast and chest wall boundaries simultaneously.

4. Invisible/complex anatomical appearance in the first-few and last-few slices (see Figure 13) which make active contour unable to find the right edges to approach and similar intensity homogeneity between the regions in the image also can affect the active contour movement/evolution (most breast and chest wall boundaries are visible in the middle slices). In this case (see Figure 13), a single active contour tends to over-segment the breast region due to invisible/weak edges along the boundary.
5. Using a single active contour to segment both boundaries simultaneously mean it is essential to get an initial mask that is close to these two boundaries. Unfortunately, to automatically get such mask is very difficult especially the bottom part of the breast where other organs appear (lung, liver and heart). In our case, we solved this problem using a generalised 2D mathematical model (the model of the breast shape) which is fast and can automatically estimate the initial boundary of the chest wall by generating two quadratic equations which eventually evolve using the GACM method.

Therefore, in our study to estimate the chest wall boundary we developed a method consists of two separate sub-methods that firstly estimates the breast boundary followed by contours evolution. The initial contours were determined
615 automatically based on the generalised 2D breast model and were evolved by exploiting the inflation and deflation forces of the GACM.

5.3. Computational Efficiency

In terms of computational efficiency the proposed method took on average 4.13 ± 1.3 seconds to find both breast and pectoral muscle boundaries with the
620 following parameter settings: $i = 100$, $s = 1.0$, $d = 10$, $b = -1$ for y_U^0 and $b = 1$ for y_L^0 . This is including the pre-processing and post-processing steps. The GACM itself took on average 3.1 ± 1.2 seconds to find the pectoral muscle boundary. Employing our proposed method is easy in terms of the choice of the parameters due to its consistency over a wide range of different parameter
625 values. For example, the choice of parameters i in the range $[70, \dots, 100]$, d in the range $[5, \dots, 10]$, b in the range $[0.6, 1.0]([-1.0(-0.6)])$ and s in the range $[0.4, \dots, 1.0]$ should produce a consistent performance based on our experimental results.

5.4. Qualitative Comparison

Quantitative comparison of different studies in the literature is very difficult
630 due to the unavailability of data from the other authors, different evaluation metrics and different numbers of images used. Table 2 shows qualitative comparison with the existing studies in the literature. Note that each study has its own dataset which makes a direct comparison difficult. Nevertheless, for the
635 sake of comparison, the proposed method achieved up to $\ddot{J} = 81.1\%$, $\ddot{D} = 89.4\%$, $\ddot{A} = 96.1\%$, $\ddot{S} = 88.1\%$, $\bar{S} = 98.4\%$ and $\nabla D = 5.71mm$ when tested on the QIN dataset. We further evaluate the proposed method on our own dataset and it achieved $\ddot{J} = 84.9\%$, $\ddot{D} = 92.3\%$, $\ddot{A} = 97.8\%$, $\ddot{S} = 90.2\%$, $\bar{S} = 98.8\%$ and $\nabla D = 4.92mm$ based on 50 patients. The method of Thakran *et al.* [7] reported
640 volumetric evaluation of $\ddot{J} = 95.1\%$ and $\ddot{D} = 97.7$ based on 30 patients. The

methods of Fooladivanda *et al.* [9], Milenković *et al.* [8], Jiang *et al.* (2017) [11] and Wu *et al.* [10] produced very similar results between $\ddot{D} = 95$ to 96.4%. Note that studies in [9, 11] have made volumetric evaluation whereas the majority of the studies in the literature made 2D evaluation.

Table 2: Qualitative comparison with the existing studies.

Authors	$\ddot{J}(\%)$	$\ddot{D}(\%)$	# Patients	Evaluation
Proposed	81.1	89.4	9	2D (QIN dataset)
	84.9	92.3	50	2D (Own dataset)
Thakran <i>et al.</i> (2018) [7]	95.1	97.7	30	3D
Fooladivanda <i>et al.</i> (2017) [9]	-	96.4	42	2D
Milenković <i>et al.</i> (2015) [8]	-	96.1	52	2D
Jiang <i>et al.</i> (2017) [11]	-	95.8	100	3D
Wu <i>et al.</i> (2013) [10]	-	95	60	2D
Gubern-Mérida (2015) [5]	-	94	27	2D
Rosado-Toro <i>et al.</i> (2015) [6]	-	92	14	2D
Giannini <i>et al.</i> (2010) [4]	-	79	31	2D

Giannini *et al.* [4] reported $\ddot{S} = 79\% \pm 9\%$, $\ddot{P} = 82\% \pm 10\%$ and $\ddot{R} = 95\% \pm 2\%$ based on 31 female patients, whereas our proposed method achieved $\ddot{P} = 94\% \pm 7.2\%$ and $\ddot{R} = 87.1\% \pm 6.2\%$. The metric \ddot{P} is the number of pixels in the intersection of segmentation and reference (manual segmentation), divided by the number of pixels in the segmentation alone. The metric \ddot{R} measures the ratio of the number of pixels in the intersection of segmentation and reference, to the number of pixels in the reference. The study of Gubern-Mérida *et al.* [5] reported $\ddot{D} = 94\% \pm 3\%$ and $\ddot{S} = 96\% \pm 2\%$ based on 27 female patients. From the results of the existing studies presented in 2, we achieved comparable performance considering the size of dataset used in our study (evaluated on 59 patients). In terms of ground truth, our manual segmentation on each slice was provided by an experienced observer (QIN dataset) and an expert radiologist

(our own dataset). This is similar to the studies in [5, 9, 10] where a single experienced observer/an expert radiologist was used to provide the manual annotation. Although the other studies used two observers/radiologists to provide their annotation, each slice/scan/patient was annotated by one radiologist only (another radiologist provides annotation for another patient) such as the studies in [4, 6]. This means, using two radiologists are to speed up the process of providing ground truth because it is time consuming.

5.5. Study limitations

The main limitations of this study is that we are unable to compare our results quantitatively against the other methods in the literature due to the absence of data with ground truth or manual annotation available publicly. To address this issue, we plan to make our ground truth data available so that future researchers can compare their results with our results quantitatively. Furthermore, implementing the existing studies in the literature from scratch is time consuming and the risk of developing/implementing it incorrectly is high. Another limitation of our study is no quantitative reproducibility has been established/provided for the QIN dataset. It is extremely time consuming for our radiologist to provide his own annotations and make quantitative comparison with our own annotation.

5.6. Future work

For future work we plan to improve the contours' convergence, hence boosting the overall performance of the proposed method. We plan to employ a robust segmentation technique to improve the accuracy of breast boundary. The estimated breast boundary influences most of the important landmarks in the 2D model such as p_3 , p_4 , p_5 , p_6 , v_1 and v_2 . For example, a poor estimation of breast boundary resulting poor location of these points in the 2D model, hence poor initialisation of y_U^0 and y_L^0 . Therefore, it is necessary to have a more robust method to estimate the breast boundary. However, achieving an optimum

685 contours convergence is difficult because the chest wall boundary sometimes ob-
scure or attach/overlapping with the lung/heart/liver. This will be very difficult
for the active contours to find the actual chest wall boundary. Alternative so-
lution would be to segment the lung/heart/liver separately followed by finding
the chest wall using active contours.

690 6. Conclusions

We have developed a new breast segmentation method for MR images using
a generalised 2D mathematical breast model in conjunction with the geodesic
active contour model (GACM). The 2D breast model was developed based on an
empirical and quantitative evaluation to define a general shape (axial plane) of
695 the breast in MR images. The breast boundary can be estimated based on edge
characteristics, whereas the pectoral muscle boundary can be estimated using
geodesic active contour models using inflation and deflation forces. Experimen-
tal results show that the method developed is not sensitive to its parameters and
produced consistent results across wide ranges of parameter values. Moreover,
700 both quantitative and qualitative results show that our method is robust in es-
timating both the breast and pectoral boundaries. Although it is very difficult
to make quantitative conclusions, a visual comparison shows that our method
produced results that are comparable with those from the current studies in the
literature.

705 Acknowledgment

This research was undertaken as part of the Decision Support and Informa-
tion Management System for Breast Cancer (DESIREE) project. The project
has received funding from the European Union's Horizon 2020 research and
innovation programme under grant agreement No 690238.

710 References

- [1] Cancer Research UK, Breast cancer statistics (2014).
 URL [http://www.cancerresearchuk.org/health-professional/
 cancer-statistics/statistics-by-cancer-type/breast-cancer#
 heading-Zero](http://www.cancerresearchuk.org/health-professional/cancer-statistics/statistics-by-cancer-type/breast-cancer#heading-Zero)
- 715 [2] Cancer Research UK, Breast cancer statistics (2014).
 URL [http://www.cancerresearchuk.org/health-professional/
 cancer-statistics/statistics-by-cancer-type/breast-cancer/
 incidence-invasive#heading-Eleven](http://www.cancerresearchuk.org/health-professional/cancer-statistics/statistics-by-cancer-type/breast-cancer/incidence-invasive#heading-Eleven)
- [3] L. Wang, K. Filippatos, O. Friman, H. K. Hahn, Fully automated segmen-
 720 tation of the pectoralis muscle boundary in breast mr images, Vol. 7963,
 2011, pp. 7963–7963–8. doi:10.1117/12.877645.
 URL <http://dx.doi.org/10.1117/12.877645>
- [4] V. Giannini, A. Vignati, L. Morra, D. Persano, D. Brizzi, L. Carbonaro,
 A. Bert, F. Sardanelli, D. Regge, A fully automatic algorithm for seg-
 725 mentation of the breasts in dce-mr images, in: 2010 Annual International
 Conference of the IEEE Engineering in Medicine and Biology, 2010, pp.
 3146–3149.
- [5] A. Gubern-Mérida, M. Kallenberg, R. M. Mann, R. Martí, N. Karssemeijer,
 Breast segmentation and density estimation in breast mri. a fully automatic
 730 framework., IEEE Trans. Biomedical and Health Informatics 19 (1) (2015)
 349–357.
- [6] J. A. Rosado-Toro, T. Barr, J.-P. Galons, M. T. Marron, A. Stopeck,
 C. Thomson, P. Thomson, D. Carroll, E. Wolf, M. Altbach, J. J. Rodríguez,
 Automated breast segmentation of fat and water mr images using dynamic
 735 programming, Academic Radiology 22 (2) (2015) 139–148.
- [7] S. Thakran, S. Chatterjee, M. Singhal, A. S. R. K. Gupta, Automatic outer
 and inner breast tissue segmentation using multi-parametric mri images of

breast tumor patients, PLoS ONE 13 (1) (2018) e0190348.

URL .<https://doi.org/10.1371/journal.pone.0190348>

- 740 [8] J. Milenković, O. Chambers, M. M. Mušič, J. F. Tasič, Automated breast-region segmentation in the axial breast mr images, Computers in Biology and Medicine 62 (2015) 55–64.
- [9] A. Fooladivanda, S. B. Shokouhi, N. Ahmadinejad, Breast-region segmentation in mri using chest region atlas and svm, Turkish Journal of Electrical
745 Engineering & Computer Sciences 25 (2017) 4575–4592.
- [10] S. Wu, S. P. Weinstein, E. F. Conant, M. D. Schnall, D. Kontos, Automated chest wall line detection for whole-breast segmentation in sagittal breast mr images, Med. Phys. 40 (4) (2013) 1–12.
- [11] L. Jiang, X. Hu, Q. Xiao, Y. Gu, Q. Li, Fully automated segmentation of
750 whole breast using dynamic programming in dynamic contrast enhanced mr images, Med. Phys. 44 (6) (2017) 2400–2414.
- [12] A. Yoo, K. W. Minn, U. S. Jin, Magnetic resonance imaging-based volumetric analysis and its relationship to actual breast weight, Archives of Plastic Surgery 40 (2013) 203–208.
- 755 [13] D. J. Thompson, M. O. Leach, S. A. G. G. Kwan-Lim, S. J. Ramus, I. Warsi, F. Lennard, M. Khazen, E. Bryant, S. Reed, C. R. M. Boggis, D. G. Evans, R. A. Eeles, D. F. Easton, R. M. L. Warren, T. U. study of MRI screening for breast cancer in women at high risk (MARIBS), Assessing the usefulness of a novel mri-based breast density estimation algorithm in a cohort of
760 women at high genetic risk of breast cancer: the UK MARIBS study, Breast Cancer Research 11 (2009) R80.
- [14] C. Gnonnou, N. Smaoui, Segmentation and 3d reconstruction of mri images for breast cancer detection, in: International Image Processing, Applications and Systems Conference, 2014, pp. 1–6. doi:10.1109/IPAS.2014.
765 7043316.

- [15] J. S. *et al.*, The mammographic image analysis society digital mammogram database, in: Proc. Excerpta Med. Int. Congr. Ser., 1994, pp. 375–378.
- [16] I. C. Moreira, I. Amaral, I. Domingues, A. Cardoso, M. J. Cardoso, J. S. Cardoso, Inbreast: toward a full-field digital mammographic database, Acad Radiol. 19 (2) (2011) 236–428.
- [17] M. A. G. Lopez, N. G. de Posada, D. C. Moura, R. R. Pollan, J. M. F. Valiente, C. S. Ortega, M. R. del Solar, G. D. Herrero, I. M. A. P. Ramos, J. P. Loureiro, T. C. Fernandes, B. M. F. de Araújo, Bcdr: A breast cancer digital repository, in: ICEM15: 15th International Conference on Experimental Mechanics, FEUP-EURASEM-APAET, 2012, pp. 1–5.
- [18] M. Heath, K. Bowyer, D. Kopans, R. Moore, W. P. Kegelmeyer, The digital database for screening mammography, in: Proceedings of the Fifth International Workshop on Digital Mammography, Medical Physics Publishing, 2001, pp. 212–218.
- [19] G. Ertas, H. O. Gülür, O. Osman, O. N. Uşan, M. Tunaci, M. Dursu, Breast MR segmentation and lesion detection with cellular neural networks and 3d template matching, Comp. Biol. and Med. 38 (1) (2008) 116–126.
- [20] T. Twellmann, O. Lichte, T. W. Nattkemper, An adaptive tissue characterization network for model-free visualization of dynamic contrast-enhanced magnetic resonance image data, IEEE Transactions on Medical Imaging 24 (10) (2005) 1256–1266. doi:10.1109/TMI.2005.854517.
- [21] T. Lee, Active contour models, Master’s thesis, Oregon State University, the United States (2005).
- [22] M. Kass, A. Witkin, D. Terzopoulos, Snakes: Active contour models, Int. J. Comput. Vision 55 (7) (1992) 14–26.
- [23] M. Ciecholewski, An edge-based active contour model using an inflation/deflation force with a damping coefficient, Expert Systems with Applications 44 (2016) 22–36.

- [24] L. Álvarez, L. Baumela, P. Henríquez, P. Márquez-Neila, Morphological snakes, in: 2010 IEEE Computer Society Conference on Computer Vision and Pattern Recognition, 2010, pp. 2197–2202. doi:10.1109/CVPR.2010.5539900.
- [25] M. A. Wirth, A. Stapinski, Segmentation of the breast region in mammograms using snakes, in: First Canadian Conference on Computer and Robot Vision, 2004. Proceedings., 2004, pp. 385–392. doi:10.1109/CCCRV.2004.1301473.
- [26] V. Miller, D. Breen, M. Wozny, Extracting geometric models through constraint minimization, in: Proceedings of the 1st Conference on Visualization '90, VIS '90, IEEE Computer Society Press, Los Alamitos, CA, USA, 1990, pp. 74–82.
URL <http://dl.acm.org/citation.cfm?id=949531.949543>
- [27] J. Miller, D. Breen, W. Lorensen, R. O'Bara, M. Wozny, Geometrically deformed models: A method for extracting closed geometric models from volume data, SIGGRAPH Comput. Graph. 25 (4) (1991) 217–226. doi:10.1145/127719.122742.
URL <http://doi.acm.org/10.1145/127719.122742>
- [28] T. F. Chan, L. A. Vese, Active contours without edges, IEEE Transactions on Image Processing 10 (2) (2001) 266–277. doi:10.1109/83.902291.
- [29] C. Li, R. Huang, Z. Ding, J. C. Gatenby, D. N. Metaxas, J. C. Gore, A level set method for image segmentation in the presence of intensity inhomogeneities with application to mri, IEEE Transactions on Image Processing 20 (7) (2011) 2007–2016. doi:10.1109/TIP.2011.2146190.
- [30] K. Zhang, H. Song, L. Zhang, Active contours driven by local image fitting energy, Pattern Recognition 43 (4) (2010) 1199–1206.
- [31] A. Belaid, D. Boukerroui, Y. Maingourd, J. Lerallut, Phase based level set

segmentation of ultrasound images, in: 2009 9th International Conference on Information Technology and Applications in Biomedicine, 2009, pp. 1–4.

- [32] A. Khadidos, V. Sanchez, C.-T. Li, Weighted level set evolution based on local edge features for medical image segmentation, *IEEE Transactions on Image Processing* 26 (4) (2017) 69–82.
- [33] H. S. K. Zhang, L. Zhang, D. Zhang, Reinitialization-free level set evolution via reaction-diffusion, *IEEE Transactions on Image Processing* 22 (1) (2013) 258–271.
- [34] V. Estellers, D. Zosso, X. Bresson, J.-P. Thiran, Harmonic active contours, *IEEE Transactions on Image Processing* 23 (1) (2014) 69–82.
- [35] V. Caselles, R. Kimmel, G. Sapiro, Geodesic active contours, *International Journal of Computer Vision* 22 (1) (1997) 61–79.
- [36] W. C. Y.-l. C. Y. L. L.-W. T. Y. Zhou, W.-R. Shi, D.-Q. Chen, Active contours driven by localizing region and edge-based intensity fitting energy with application to segmentation of the left ventricle in cardiac ct images, *Neurocomputing* 156 (2015) 199–210.
- [37] K. Zuiderveld, Contrast limited adaptive histogram equalization, in: *Proceedings of the Graphic Gems IV*, San Diego: Academic Press Professional, 1994, pp. 474–485.
- [38] N. Otsu, A threshold selection method from gray-level histograms, *IEEE Transactions on Systems, Man, and Cybernetics* 9 (1) (1979) 62–66. doi: 10.1109/TSMC.1979.4310076.
- [39] M. Kass, A. Witkin, D. Terzopoulos, Snakes: Active contour models, *International Journal of Computer Vision* 1 (4) (1988) 321–331. doi: 10.1007/BF00133570.
URL <https://doi.org/10.1007/BF00133570>

- [40] N. Paragios, R. Deriche, Geodesic active contours and level sets for the detection and tracking of moving objects, *IEEE Transactions on Pattern Analysis and Machine Intelligence* 22 (3) (2000) 266–280. doi:10.1109/34.841758.
- [41] National biomedical imaging archive (nbia).
URL <https://imaging.nci.nih.gov/ncia/login.jsf>
- [42] W. Huang, X. Li, Y. Chen, X. Li, M. C. Chang, M. J. Oborski, D. I. Malyarenko, M. Muzi, G. H. Jajamovich, A. Fedorov, A. Tudorica, S. N. Gupta, C. M. Laymon, K. I. Marro, H. A. Dyvorne, J. V. Miller, D. P. Barbodiak, T. L. Chenevert, T. E. Yankeelov, J. M. Mountz, P. E. Kinahan, R. Kikinis, B. Taouli, F. Fennessy, J. Kalpathy-Cramer, The cancer imaging archive: Variations of dynamic contrast-enhanced magnetic resonance imaging in evaluation of breast cancer therapy response: a multicenter data analysis challenge (2014).
URL <http://doi.org/10.7937/K9/TCIA.2014.A2N1IX0X>
- [43] Wikipedia, Jaccard index.
URL https://en.wikipedia.org/wiki/Jaccard_index
- [44] Wikipedia, Sørensen-Dice coefficient.
URL https://en.wikipedia.org/wiki/S%C3%B8rensen%E2%80%93Dice_coefficient
- [45] Wikipedia, Hausdorff distance.
URL https://en.wikipedia.org/wiki/Hausdorff_distance